ELSEVIER

Contents lists available at ScienceDirect

Digestive and Liver Disease

journal homepage: www.elsevier.com/locate/dld

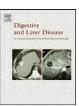

Review Article

Liver transplantation for the treatment of nodular regenerative hyperplasia

Tommaso Maria Manzia^{a,*}, Gianpiero Gravante^b, Daniele Di Paolo^c, Giuseppe Orlando^d, Luca Toti^a, Maria Irene Bellini^b, Paolo Ciano^a, Mario Angelico^c, Giuseppe Tisone^a

- ^a Transplant Unit, Policlinico Tor Vergata, Tor Vergata University, Rome, Italy
- ^b Department of Hepatobiliary and Pancreatic Surgery, University Hospitals of Leicester, Leicester, United Kingdom
- ^c Hepatology Unit, Department of Internal Medicine, Tor Vergata University, Rome, Italy
- d Wake Forest Institute for Regenerative Medicine, Winston Salem, NC, USA

ARTICLE INFO

Article history: Received 16 September 2010 Accepted 4 April 2011 Available online 20 May 2011

Keywords: Liver transplantation Nodular regenerative hyperplasia Portal hypertension

ABSTRACT

Background: Nodular regenerative hyperplasia (NRH) is the leading cause of non-cirrhotic portal hypertension in Western countries. Although some patients are successfully managed medically or with shunting procedures, others require liver transplantation. The aim of this review was to assess the overall results obtained with liver transplantation and to better define its role in this setting.

Methods: Systematic review of all published studies on liver transplantation for NRH without language restrictions, in Medline, Embase and Cochrane Library databases through March 2010.

Results: 17 studies including a total of 73 patients were identified; 47 (64.3%) were excluded due to lacking inclusion criteria or clinical data and 26 (35.7%) were analysed. Before liver transplantation, the most frequent clinical presentation was gastroesophageal bleeding (65.3%) followed by ascites (61.5%), hepatic encephalopathy (30.7%) and liver failure (11.5%). The mean follow-up reported after liver transplantation was 30.6 ± 27.6 months and patient and graft survival rate was 78.3%. Only one case reported a NRH recurrence 7 years after liver transplantation (LT).

Conclusions: Although there are no hard data supporting the role of liver transplantation in symptomatic NRH, onset of severe portal hypertension in this setting may represent a valid indication.

© 2011 Editrice Gastroenterologica Italiana S.r.l. Published by Elsevier Ltd. All rights reserved.

1. Introduction

Nodular regenerative hyperplasia (NRH) is a rare chronic liver disease, potentially evolving to non-cirrhotic portal hypertension [1]. NRH was first described by Steiner [2] and has an incidence of 2.5% in post-mortem studies [3,4] and 0.5% in liver biopsies [2]. Six percent of liver biopsies performed in potential living liver donors detected NRH [5].

NRH represents the end manifestation of the chronic liver damage caused by a spectrum of systemic diseases; it consists of a diffuse liver micro-nodular transformation as a reflection of progressive degrees of hepatic portal venopathy [6]. The pathogenesis seems to include chronic hepatic ischemia caused by phlebitis and thrombosis of small portal veins which results in hyperplasia of acini with preserved arterial blood flow [7,8]. The ischemia leads to atrophy and apoptosis and a compensatory hyperplasia and regenerative nodules in the unaffected areas [9,10].

NRH is a pathological finding that describes a liver with multiple small nodules and minimal or no hepatic fibrosis [11,12]. The nodules are composed of hepatocytes, usually in double-cell plates,

hyperplastic in some areas and atrophic in others [13–16]. No other non-invasive diagnostic tools demonstrated a sufficient sensibility and specificity for the diagnosis of NRH [18–20].

Although NRH is asymptomatic in most of the cases, portal hypertension stigmata [21–24] represent the end manifestation of the disease requiring liver transplantation (LT) [3,25,26]. It seems likely that most patients with 'idiopathic' portal hypertension have NRH although this point may still be debatable [27,28].

Although the cause of NRH is not yet fully understood, NRH seems to be a secondary effect of a hypercoagulable state associated with several other diseases [28–32]. Most of these aetiologies exert their effects by modifying liver inflow and outflow [33-35], altering the small portal and hepatic microcirculation and stimulating the ischemia/regeneration process as mentioned above [24]. Examples have been described in several human immunodeficiency virus (HIV)-infected patients with symptomatic non-cirrhotic portal hypertension [28,36-48]. In fact, NRH has been associated with haematological disorders such as myeloproliferative [24] and lymphoproliferative diseases [24,29–31,49–54], polycythemia, hyperhomocysteinemia, primary hypogammaglobulinemia and common variable immunodeficiency [55]; systemic autoimmune diseases such as systemic lupus erythematosus [56,51], rheumatoid arthritis [57], anti-phospholipid syndrome, scleroderma [58], progressive systemic sclerosis, Sjogren's syndrome [59], polyarteri-

^{*} Corresponding author. Tel.: +39 0651002280; fax: +39 065922681. E-mail address: tomanzia@libero.it (T.M. Manzia).

tis nodosa, chronic granulomatous disease, Felty's syndrome [60]; immunosuppressive drugs as azathioprine [61–66] and systemic chemotherapy [67–69].

NRH was also described with primary coagulopathies such as anti-cardiolipin and anti phospholipid antibodies or factor V Leiden mutations [70–72] and in Turner's syndrome [73,74]. Histological patterns similar to NRH were found in explanted liver in patients who underwent LT due to Budd Chiari syndrome [75].

Some authors believe that the prognosis in patients with NRH is related more to the severity of the underlying systemic disorder than to hepatic involvement [25]. Others believe that the prognosis depends on the existence and severity of portal hypertension, which occurs in about 50% of cases, either as a presenting symptom or as a late complication [3].

Treatment for NRH should involve the correction of the hypercoagulable state [76] and should be focused on portal hypertensive complications [i.e. beta-blockers, variceal ligation and/or portosystemic shunts (TIPS)] [24]. LT must be considered only in cases showing severe portal hypertension and/or liver failure [77–79]. Anecdotal reports [33,44,62,72,77–85] and a recently illustrated series from the European Liver Transplant Registry suggest that LT may be a valuable treatment for severe NRH complicated by gastrooesophageal bleeding or cholestatic cirrhosis.

The aim of this review was to assess the overall results obtained with LT for symptomatic NRH and to possibly clarify the indications and limitations in this setting.

2. Materials and methods

2.1. Study selection and data extraction:

Published studies that described LT as treatment for NRH were searched for and selected in the MEDLINE, EMBASE and Cochrane Library databases using as key words "nodular regenerative hyperplasia", "liver transpl*", "hepatic transpl*" without language restrictions. NRH was defined as multiple regenerative nodules not surrounded by a collagen rim and usually no larger than an hepatic lobule or less than 3 mm [4,11,12,17]. Exclusion criteria consisted in articles that described NRH on a background of cirrhosis or those in which Focal Nodular Hyperplasia (FNH) or Incomplete Septal Cirrhosis (ISC) coexisted in the histological diagnosis of the explanted liver. We also excluded those articles that reported the histological evidence of NRH on explanted livers after LT when the main indication for transplantation was end-stage liver disease not related to NRH (e.g. Budd Chiari Syndrome [75]). Patients with NRH who did not undergo LT were not considered for the main analysis. Potentially relevant studies were identified by the title and the abstract and full papers were obtained and assessed in detail. A specifically designed data form was used to collect all relevant data, including details of the experimental design, patient demographics, technical aspects, outcome measures and complications. Data collection was carried out independently by two researchers and then compared. Outcomes analysed were the indications for LT as well as patient survival rates.

2.2. Statistical analysis

Data analysis was performed using the Statistical Package for the Social Sciences Windows version 13.0 (SPSS, Chicago, Illinois, USA). Descriptive statistics for qualitative variables were performed with occurrences and described with relative frequencies. The survival rate was calculated using Kaplan–Meyer methods and *p* values < 0.05 were considered significant.

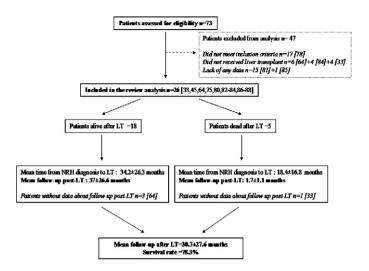

Fig. 1. Study screening and outcomes of evaluated patients.

3. Results

We identified 17 studies including a total of 73 patients [33,44,62,72,75,77–85]. Forty-seven (64.3%) of these were excluded from the analysis because they did not receive LT (n = 14)[33,62,81]or due to the lack of inclusion criteria (n=17) [75] or significant clinical data (n=16) [78,82]. The study screening and outcomes of evaluated patients are illustrated in Fig. 1. From 11 studies [33,44,62,72,77,79–81,83–85], 26 (35.6%) patients were included in the present review because they were transplanted due to NRH. The earliest case was described in 1990 [85] and the most recent series in 2008 [44]. Clinical features, liver disease stage before LT and outcome are summarized in Table 1. Nineteen (73%) patients were males and 7 (27%) were females. Mean age at diagnosis was 43 ± 10.8 years old. Mean post-LT follow-up was 37 ± 26.1 months. All cases presented a symptomatic NRH liver disease. The most frequent clinical manifestations were bleeding from gastrointestinal varices (17/26; 65.3%) followed by ascites (16/26; 61.5%), encephalopathy (8/26; 30.7%) and spontaneous bacterial peritonitis (1/26; 3.8%). Three patients (3/26; 11.5%) presented liver failure on account of NRH developed after their first LT due to non NRH-related diseases [62]. They received azathioprine therapy until NRH diagnosis which was then stopped. Treatments chosen to treat gastroesophageal bleeding before LT were endoscopic band ligation (3/26; 11.5%) [44,77,83], sclerotherapy (7/26; 26.9%) [77,79,81,84], surgical portacaval shunt (1/26; 3,8) [81] and transjugular intrahepatic portosystemic shunt (TIPS) (3/26; 11.5%) [79,80,83]. Repeated paracenteses were performed in 2 (7.6%) patients [80,84]. Partial or re-canalized portal vein thrombosis was detected before LT in 9 (34.7%) patients [33,44,72,77,79,80,85]. The mean time between the diagnosis of NRH and LT was 27.3 ± 24.8 months. Mean Child-Pugh and MELD scores at time of NRH diagnosis and at LT were 8.6 ± 2.5 and 9.5 ± 3.2 and 8.1 ± 1.3 and 14.7 ± 3.6 [MELD scores at surgery were available only in 12 (46.1%) transplanted patients | respectively. The 5-year patient and graft survival rate was 78.3% (Fig. 2).

Only one case developed NRH recurrence 7 years after LT [79]. Four (15.3%) received a combined renal and liver transplantation [79,81,84]. One of the dead patients underwent a second LT due to hepatic artery thrombosis and died during the third LT performed for intractable ascites [33]. One patient died by suicide 3 months after a successful LT [79]. Two patients died within 6 months of LT due to infectious systemic diseases, the first due to Herpes Zoster Virus encephalitis and the second due to pseudomonas sepsis [33,85]. One patient died due to the rupture of a splenic artery

Table 1Clinical features at liver transplantation and transplant outcome of patients transplanted for nodular regenerative hyperplasia-related liver disease.

Authors	Year	n	Age/Gender	Clinical manifestation	CHP-LT	MELD-LT	Complications after LT	F-U months	Status
Mc Donald et al. [85]	1990	1	47 M	ASC-HE-SBP	_	_	HZV encephalitis	4	D
Elariny et al. [84]	1994	1	44 F	ASC-BEV	_	_	=	24	Α
Gane et al. [62]	1994	3	23 M	DLF	C(11)	_	_	_	Α
			20 F	DLF	B(7)	_	_	_	Α
			28 F	DLF	B(7)	_	_	_	Α
Loinaz et al. [79]	1998	4	37 M	BEV-ASC	B(8)	16	AR, NRH rec	84	Α
			41 M	BEV	A(7)	23	Cirrhosis HCV	65	Α
			37 M	BEV-ASC	C(10)	16	_	3	D
			25 M	BEV-ASC	B(9)	17	Splenic aneurism rupture	1	D
Dumortier et al. [81]	1999	2	59 M	ASC-HE	B(9)	17	_	33	Α
			40 M	ASC	B(7)	13	_	10	Α
Radomski et al. [80]	2000	4	45 M	ASC-HE	-	_	CMV pneumonia	48	Α
			48 M	BEV-HE	-	_	_	46	Α
			54 M	ASC	-	_	_	43	Α
			39 F	BEV-ASC-HE	_	_	Pancreatitis	24	Α
Dumortier et al. [77]	2001	3	49 M	ASC-BEV	B(7)	11	_	102	Α
			41 M	BEV	B(8)	14	_	24	Α
			63 M	ASC-BEV-HE	B(9)	16	_	48	Α
Jawaid et al. [83]	2003	1	51 M	BEV	-	_	_	24	Α
Buchel et al. [72]	2005	1	51 M	HE	-	_	ANFH	24	Α
Devarbhavi et al. [33]	2007	3	55 F	ASC-BEV	_	_	HAT, Re-LT	_	D
			56 M	ASC-BEV	_	_	Sepsis	1	D
			48 M	ASC-BEV	-	_	_	48	Α
Tateo et al. [44]	2008	3	38 F	ASC-BEV	_	12	_	9	Α
			43 M	ASC-BEV	_	9	_	7	Α
			38 F	BEV	_	13	_	4	Α

F-U: follow-up; M: male; F: female; LT: liver transplant; CHP: Child-Pugh score; MELD: Model End-Stage Liver Disease; DLF: deranged liver function; NRH: nodular regenerative hyperplasia; ASC: ascites; HE: hepatic encephalopathy; SPB: spontaneous bacterial peritonitis; BEV: bleeding from esophageal varices; ANHF: avascular necrosis of the femur head; HAT: hepatic artery thrombosis; AR: acute rejection; D: dead; A: alive.

aneurism 2 weeks after LT [79]. Postoperative complications were overall reported in 10 patients (38.4%) (Table 1).

4. Discussion

Despite NRH being a well-known liver disorder [28], the optimal management is still unknown, mainly due to the rarity of the end-stage liver disease phase and the limited availability of published data. Most cases of NRH occur in patients with a previous history of prolonged and asymptomatic long-standing systemic diseases [24,29–31,49–60]. In such cases the management aims to treat the underlying disorders [3,24,53] and to remove any potential etiologic agent, such as chemotherapy (i.e. 6-Thioguanine, Busulfan, Doxorubicin, Cyclophosphamide, Chlorambucil, Cytosine arabisonide, Bleomycin, Carmustine) [67,68] or azathioprine-based immunosuppressive therapy [33,61–66].

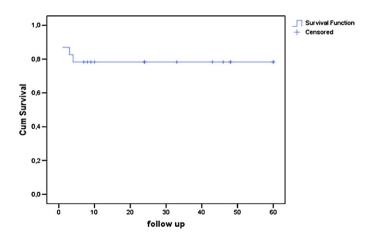

Fig. 2. Survival analysis according to Kaplan-Mayer model.

Because more than 50% of NRH cases are complicated by a symptomatic portal hypertension, the treatment should also aim to control the clinical manifestations of portal hypertension, considering LT as a definitive long-term treatment [21]. The treatment of variceal bleeding and ascites does not differ from that recommended for cirrhotic patients [44,77,79–81,83,84]; beta-blockers [81] or endoscopic treatments [44,77,79,81,83,84] have been described as an initial attempt to control symptomatic variceal bleeding and, when necessary, surgical porto-caval shunt is also a good option [81,84]. Furthermore, in the specific setting of NRH-derived portal hypertension, radiological interventions such as TIPS seem to be more useful than for the treatment of cirrhotic portal hypertension [44,79,80,83,84]. Nonetheless, in the worst scenario, namely when the whole liver is dramatically scattered by multiple diffuse nodules in a cirrhosis-like [62] fashion and/or portal hypertension occurred [33,44,72,77,79–81,83–85] the only possible strategy is to remove the native liver.

The goal of the present study is to scrutinize all cases of LT performed for NRH and reported so far, in order to investigate the role that LT may have in the treatment of NRH.

We identified 26 patients (Table 1) liver transplanted due to symptomatic or end-stage NRH.

The 5-year patient and graft survival rate was 78.3%. This result seems to be very similar to that reported for other LT indications in Europe [86,87]. Data from literature show an overall mortality rate of 19.2% (5/26 patients) with deaths occurring within the first six post operative months. NRH recurrence after LT is documented in only one case transplanted 7 years previously due to NRH and treated with azathioprine for an episode of acute rejection [79].

These data, though anecdotal, suggest that onset of NRH-end-stage liver disease or NRH-derived portal hypertension may represent a valid indication for LT.

Regarding other indications for LT, recent analyses have shown a survival benefit only for patients with MELD scores above 15 at the time of transplantation [87–89]; however, there is still debate

Table 2Clinical features, liver disease stage and outcomes of patients with nodular regenerative hyperplasia who did not undergo liver transplantation.

Authors	Year	n	Age/gender	Clinical manifestation	PH treatment	CHP	MELD	F-up (months)	Status
Gane et al. [62]	1994	6	19 F	BEV	_	A(6)	-	6	Α
			37 F	ASC	_	B(8)	_	6	Α
			41 F	_	_	A(5)	_	6	Α
			53 M	_	_	A(5)	_	6	Α
			27 M	ASC	_	B(7)	_	6	Α
			55 F	_	_	B(9)	_	6	Α
Dumortier et al. [81]	1999	4	40 M	BEV	SLC-MCS	A(5)	5	132	Α
			38 M	_	_	A(5)	4	102	Α
			28 M	_	BB	A(6)	4	63	Α
			33 M	BEV	BB-SLC	A(5)	5	60	Α
Devarbhavi et al. [33]	2007	4	18 M	ASC	_	_ ` `	_	_	D
			25 F	ASC	_	_	_	_	D
			30 F	ASC	_	-	_	_	Α
			47 M	ASC-BEV	_	_	_	_	Α

M: male; F: female; NRH: nodular regenerative hyperplasia; PH: portal hypertension. BEV: bleeding from esophageal varices; ASC: ascites; SCL: sclerotherapy; BB: beta-blocker (propanolol); D: dead; A: alive; LT: liver transplant; CHP: Child-Pugh score; MELD: Model End-Stage Liver Disease; MCS: mesenteric-cava shunt.

on whether MELD score is always an adequate representation of the severity, complexity and risks associated with a heterogeneous disease requiring LT.

Although the median MELD score at time of LT in NRH patients was 15 (range: 9–23), and therefore not too far from the value considered suitable for the other indications for LT, the main indication of LT in this setting is given by portal hypertension complications. Thus, NRH should be considered an "exception" to the MELD rule and the stigmata of portal hypertension should be considered the true indication for LT.

The small number of patients transplanted for NRH and the wide range of MELD scores (9–23) at time of LT, unfortunately do not allow to estimate the survival benefit attributable to LT.

The evaluation of transplant benefit of LT for NRH is also difficult due to the lack of published studies with an adequate follow-up, including patients with NRH who did not undergo LT. We were able to analyse only the patients included in the studies considered in the present review who did not undergo LT [33,62,81]. The main characteristics and results of patients with NRH but who did not undergo LT are summarized in Table 2. These show a survival rate of 85.8% at a mean follow-up of 39.3 \pm 47.3 months. MELD scores were available for only 4 patients, but the median Child-Pugh score was only 6 (range 5–9). Thus it is likely that the lower stage of liver disease justifies the reported good survival without LT.

In conclusion, the existing data on patients transplanted for NRH show that NRH can be considered as an "exception" to the MELD rule whereas portal hypertension should be considered the main indication for LT. The transplant benefit of LT due to NRH cannot be estimated at present. However it is conceivable that transplant benefit may exist for NRH cases with symptomatic portal hypertension with poor response to modern treatments or for patients with decompensated liver disease.

Conflict of interest statement

None to report for all authors.

List of abbreviations

LT, liver transplantation; MELD, Model for End-stage Liver Disease; NRH, nodular regenerative hyperplasia; TIPS, transjugular intrahepatic portosystemic shunt.

References

- [1] International Working Party. Terminology of nodular hepatocellular lesions. Hepatology 1995;22:983–93.
- [2] Steiner PE. Nodular regenerative hyperplasia of the liver. Am J Pathol 1959;35:943–53.
- [3] Nakanuma Y. Nodular regenerative hyperplasia of the liver: retrospective survey in autopsy series. J Clin Gastroenterol 1990;12:460-5.
- [4] Wanless IR. Micronodular transformation (nodular regenerative hyperplasia) of the liver: a report of 64 cases among 2500 autopsies and a new classification of benign hepatocellular. Hepatology 1990;11:787–97.
- [5] Minervini MI, Ruppert K, Fontes P, et al. Liver biopsy findings from healthy potential living liver donors: reasons for disqualification, silent diseases and correlation with liver injury tests. J Hepatol 2009;50: 501–10.
- [6] Chawla Y, Dhiman RK. Intrahepatic portal venopathy and related disorders of the liver. Semin Liver Dis 2008;28:270–81.
- [7] Wanless IR, Godwin TA, Allen F, et al. Nodular regenerative hyperplasia of the liver in hematologic disorders: a possible response to obliterative portal venopathy. A morphometric study of nine cases with an hypothesis on the pathogenesis. Medicine (Baltimore) 1980;59:367-79.
- [8] Farrell GC. Nodular regenerative hyperplasia. In: Feldman M, Friedman LS, Sleisinger MH, editors. Sleisinger and Fortran's gastrointestinal and liver disease. 7th ed. Philadelphia: Saunders; 2002. p. 1434.
- [9] Shimamatsu K, Wanless IR. Role of ischemia in causing apoptosis, atrophy, and nodular hyperplasia in human liver. Hepatology 1997;26: 343–50.
- [10] Arvanitaki M, Adler M. Nodular regenerative hyperplasia of the liver. A review of 14 cases. Hepatogastroenterology 2001;48:1425–9.
- [11] Thiyagarajan T, Gupta A, Limurti J, et al. Education and imaging, hepatobiliary and pancreatic: nodular regenerative hyperplasia of the liver. J Gastroenterol Hepatol 2009;24:1801.
- [12] Washington K, Lane KL, Meyers WC. Nodular regenerative hyperplasia in partial hepatectomy specimens. Am I Surg Pathol 1993:17:1151–8.
- [13] Bernard PH, Le Bail B, Cransac M, et al. Progression from idiopathic portal hypertension to incomplete septal cirrhosis with liver failure requiring liver transplantation. J Hepatol 1995;22:495–9.
- [14] Sciot R, Staessen D, Van Damme B, et al. Incomplete septal cirrhosis: histopathological aspects. Histopathology 1988;13:593–603.
- [15] Mikkelsen WP, Edmondson HA, Peters RL, et al. Extra- and intrahepatic portal hypertension without cirrhosis (hepatoportal sclerosis). Ann Surg 1965:162:602-20.
- [16] Bioulac-Sage P, Le Bail B, Bernard PH, et al. Hepatoportal sclerosis. Semin Liver Dis 1995;15:329–39.
- [17] Ibarrola C, Collina F. Clinicopathological features of nine cases of noncirrhotic portal hypertension: current definitions and criteria are inadequate. Histopathology 2003;42:251–64.
- [18] Laharie D, Vergniol J, Biolac-Sage P, et al. Usefulness of noninvasive tests in nodular regenerative hyperplasia of the liver. Eur J Gastroenterol Hepatol 2010;22:487–93.
- [19] Ames JT, Federle MP, Chopra K. Distinguishing clinical and imaging features of nodular regenerative hyperplasia and large regenerative nodules of the liver. Clin Radiol 2009;64:1190-5.
- [20] von Herbay A, Westendorff J, Gregor M. Contrast-enhanced ultrasound with SonoVue: differentiation between benign and malignant focal liver lesions in 317 patients. J Clin Ultrasound 2010;38:1–9.
- [21] Reshamwala PA, Kleiner DE, Heller T. Nodular regenerative hyperplasia: not all nodules are created equal. Hepatology 2006;44:7–14.

- [22] Ibarrola C, Colina F. Clinicopathological features of nine cases of noncirrhotic portal hypertension: current definitions and criteria are inadequate. Histopathology 2003;42:251–64.
- [23] Nakanuma Y, Hoso M, Sasaki M, et al. Histopathology of the liver in non-cirrhotic portal hypertension of unknown aetiology. Histopathology 1996;28:195–204.
- [24] Naber AH, Van Haelst U, Yap SH. Nodular regenerative hyperplasia of the liver: an important cause of portal hypertension in non-cirrhotic patients. J Hepatol 1991;12:94–9.
- [25] Colina F, Alberti N, Solis JA, et al. Diffuse nodular regenerative hyperplasia of the liver (DNRH). A clinicopathologic study of 24 cases. Liver 1989;9:253–65.
- [26] Stromeyer FW, Ishak KG. Nodular transformation (nodular "regenerative" hyperplasia) of the liver. A clinicopathologic study of 30 cases. Hum Pathol 1981:12:60-71
- [27] Ueno S, Tanabe G, Sueyoshi K, et al. Hepatic hemodynamics in a patient with nodular regenerative hyperplasia. Am J Gastroenterol 1996;91:1012–5.
- [28] Mallet VO, Varthaman A, Lasne D, et al. Acquired protein S deficiency leads to obliterative portal venopathy and to compensatory nodular regenerative hyperplasia in HIV-infected patients. AIDS 2009;23:1511–8.
- [29] Hillaire S, Bonte E, Denninger MH, et al. Idiopathic non-cirrhotic intrahepatic portal hypertension in the West: a re-evaluation in 28 patients. Gut 2002;51:275–80.
- [30] Al-Mukhaizeem KA, Rosenberg A, Sherker AH. Nodular regenerative hyperplasia of the liver: an under-recognized cause of portal hypertension in hematological disorders. Am | Hematol 2004;75:225–30.
- [31] Klein SK, Slim EJ, de Kruif MD, et al. Is chronic HIV infection associated with venous thrombotic disease? A systematic review. Neth J Med 2005;63:129.
- [32] Gris JC, Toulon P, Brun S, et al. The relationship between plasma microparticles, protein S and anticardiolipin antibodies in patients with human immunodeficiency virus infection. Thromb Haemost 1996;76:38–45.
- [33] Devarbhavi H, Abraham S, Kamath PS. Significance of nodular regenerative hyperplasia occurring de novo following liver transplantation. Liver Transpl 2007:13:1552.
- [34] Kakar S, Kamath PS, Burgart LJ. Sinusoidal dilatation and congestion in liver biopsy: is it always due to venous outflow impairment? Arch Pathol Lab Med 2004:128:901–4.
- [35] Kondo F. Benign nodular hepatocellular lesions caused by abnormal hepatic circulation: etiological analysis and introduction of a new concept. J Gastroenterol Hepatol 2001;16:1319–28.
- [36] Dinh MH, Stosor V, Rao SM, et al. Cryptogenic liver disease in HIV-seropositive men. HIV Med 2009;10:447–53.
- [37] Mallet V, Blanchard P, Verkarre V, et al. Nodular regenerative hyperplasia is a new cause of chronic liver disease in HIV-infected patients. AIDS 2007:21:187-92
- [38] Garvey LJ, Thomson EC, Lloyd J, et al. Nodular regenerative hyperplasia is a new cause of chronic liver disease in HIV-infected patients. AIDS 2007;21:1494–5.
- [39] Arey B, Markov M, Ravi J, Prevette E, et al. Nodular regenerative hyperplasia of liver as a consequence of ART. AIDS 2007;21:1066–8.
- [40] Sandrine PF, Sylvie A, Andre E, et al. Nodular regenerative hyperplasia: a new serious antiretroviral drugs side effect? AIDS 2007;21:1498–9.
- [41] Maida I, Garcia-Gasco P, Sotgiu G, et al. Antiretroviral-associated portal hypertension: a new clinical condition? Prevalence, predictors and outcome. Antivir Ther 2008:13:103-7.
- [42] Maida I, Nunez M, Rios MJ, et al. Severe liver disease associated with prolonged exposure to antiretroviral drugs. J Acquir Immune Defic Syndr 2006;42:177–82.
- [43] Saifee S, Joelson D, Braude J, et al. Noncirrhotic portal hypertension in patients with human immunodeficiency virus-1 infection. Clin Gastroenterol Hepatol 2008:6:1167–9.
- [44] Tateo M, Sebagh M, Bralet MP, et al. A new indication for liver transplantation: nodular regenerative hyperplasia in human immunodeficiency virus-infected patients. Liver Transpl 2008;14:1194–8.
- [45] Chang PE, Miquel R, Blanco JL, et al. Idiopathic portal hypertension in patients with HIV infection treated with highly active antiretroviral therapy. Am J Gastroenterol 2009;104:1707–14.
- [46] Kovari H, Ledergerber B, Peter U, et al. Association of noncirrhotic portal hypertension in HIV-infected persons and antiretroviral therapy with didanosine: a nested case-control study. Clin Infect Dis 2009;49:626–35.
- [47] Schiano TD, Kotler DP, Ferran E, et al. Hepatoportal sclerosis as a cause of noncirrhotic portal hypertension in patients with HIV. Am J Gastroenterol 2007:102:2536–40.
- [48] Podevin P, Spiridon G, Terris B, et al. Nodular regenerative hyperplasia of the liver after IL-2 therapy in an HIV-infected patient. AIDS 2006;20:313–5.
- [49] Gonzalez-Alegre MT, Guerra-Vales JM, Martinez G, et al. Nodular regenerative hyperplasia of the liver and Hodgkin's disease: a case report. Acta Gastroenterol Belg 2004;67:358–60.
- [50] Malamut G, Ziol M, Suarez F, et al. Nodular regenerative hyperplasia: the main liver disease in patients with primary hypogammaglobulinemia and hepatic abnormalities. J Hepatol 2008;48:74–82.
- [51] Sekiya M, Sekigawa I, Hishikawa T, et al. Nodular regenerative hyperplasia of the liver in systemic lupus erythematosus. The relationship with anticardiolipin antibody and lupus anticoagulant. Scand J Rheumatol 1997;26:215–7.
- [52] Gonzalez-Alvaro I, Carmona-Ortell L, Amigo-Etxenagusia A, et al. Nodular regenerative hyperplasia of the liver and primary Sjogren's syndrome. J Rheumatol 1994;21:168–9.
- [53] Hussain N, Feld JJ, Kleiner DE, et al. Hepatic abnormalities in patients with chronic granulomatous disease. Hepatology 2007;45:675–83.

- [54] Voinchet O, Degott C, Scoazec JY, et al. Peliosis hepatis, nodular regenerative hyperplasia of the liver, and lightchain deposition in a patient with Waldenstrom's macroglobulinemia. Gastroenterology 1988;95:482–6.
- [55] Ward C, Lucas M, Piris J, et al. Abnormal liver function in common variable immunodeficiency disorders due to nodular regenerative hyperplasia. Clin Exp Immunol 2008;153:331–7.
- [56] Leung VK, Loke TK, Luk IS, et al. Nodular regenerative hyperplasia of the liver associated with systemic lupus erythematosus: three cases. Hong Kong Med J 2009;15:139–42.
- [57] Harris M, Rash RM, Dymock IW. Nodular, non-cirrhotic liver associated with portal hypertension in a patient with rheumatoid arthritis. J Clin Pathol 1974;27:963–6.
- [58] McMahon RF, Babbs C, Warnes TW. Nodular regenerative hyperplasia of the liver, CREST syndrome and primary biliary cirrhosis: an overlap syndrome? Gut 1989;30:1430-3.
- [59] Gonzalez-Alvaro I, Carmona-Ortell L, Amigo-Etxenagusia A, et al. Nodular regenerative hyperplasia of the liver and primary Sjogren's syndrome. J Rheumatol 1994;21:168–9.
- [60] Blendis LM, Parkinson MC, Shilkin KB, et al. Nodular regenerative hyperplasia of the liver in Felty's syndrome. Q J Med 1974;43:25–32.
- [61] Breen DP, Marinaki AM, Arenas M, et al. Pharmacogenetic association with adverse drug reactions to azathioprine immunosuppressive therapy following liver transplantation. Liver Transpl 2005;11:826–33.
- [62] Gane E, Portmann B, Saxena R, et al. Nodular regenerative hyperplasia of the liver graft after liver transplantation. Hepatology 1994;20:88-94.
- [63] Krasinskas A. The significance of nodular regenerative hyperplasia in the transplanted liver. Liver Transpl 2007;13:1496–7.
- [64] Buster EH, van Vuuren HJ, Zondervan PE, et al. Thiopurine-methyltransferase and inosine triphosphate pyrophosphatase polymorphism in a liver transplant recipient developing nodular regenerative hyperplasia on low-dose azathioprine. Eur J Gastroenterol 2008;20:68–72.
- [65] Buffet C, Cantarovitch M, Pelletier G, et al. Three cases of nodular generative hyperplasia of the liver following renal transplantation. Nephrol Dial Transplant 1998;3:327–30.
- [66] de Boer NK, Mulder CJ, van Bodegraven AA. Nodular regenerative hyperplasia and thiopurines: the case for level-dependent toxicity. Liver Transpl 2005;11:1300-1.
- [67] van den Broek MA, Olde Damink SW, Driessen A, et al. Nodular regenerative hyperplasia secondary to neoadjuvant chemotherapy for colorectal liver metastates. Case Report Med 2009:45795.
- [68] Hubert C, Sempoux C, Hormans Y, et al. Nodular regenerative hyperplasia: a deleterious consequence of chemotherapy for colorectal liver metastases? Liver Int 2007;27:938–43.
- [69] Sebagh M, Farges O, Samuel D, et al. Nodular regenerative hyperplasia of the liver following orthotopic liver transplantation. Transplant Proc 1995:27:2510-1.
- [70] Morla RM, Ramos-Casals M, Garcia-Carrasco M, et al. Nodular regenerative hyperplasia of the liver and antiphospholipid antibodies: report of two cases and review of the literature. Lupus 1999;8:160–3.
- [71] Levy S, Diebold MD, Nguyen P, et al. Nodular regenerative hyperplasia of the liver associated with a factor V Leiden mutation. Eur J Gastroenterol Hepatol 1998:10:721
- [72] Buchel O, Roskams T, Van Damme B, et al. Nodular regenerative hyperplasia, portal vein thrombosis, and avascular hip necrosis due to hyperhomocysteinaemia. Gut 2005:54:1021–3.
- [73] de Ledinghen V, Levillain P, Besson I, et al. Nodular regenerative hyperplasia of the liver and Turner syndrome. Gastroenterol Clin Biol 1994:18:898–9.
- [74] Thevenot T, Dhote R, Tulliez M, et al. Turner syndrome and nodular regenerative hyperplasia of the liver. Ann Med Intern 1998;149:295–6.
- [75] Cazals-Hatem D, Vilgrain V, Genin P, et al. Arterial and portal circulation and parenchymal changes in Budd–Chiari syndrome: a study in 17 explanted livers. Hepatology 2003;37:510–9.
- [76] Bihl F, Janssens F, Boehlen F, et al. Anticoagulant therapy for nodular regenerative hyperplasia in a HIV-infected patient. BMC Gastroenterol 2010;10:6.
- [77] Dumortier J, Bizollon T, Scoazec JY, et al. Orthotopic liver transplantation for idiopathic portal hypertension: indications and outcome. Scand J Gastroenterol 2001;36:417–22.
- [78] Krasinskas AM, Eghtesad B, Kamath PS, et al. Liver transplantation for severe intrahepatic noncirrhotic portal hypertension. Liver Transpl 2005;11:627–34.
- [79] Loinaz C, Colina F, Musella M, et al. Orthotopic liver transplantation in four patients with portal hypertension and noncirrhotic nodular liver. Hepatogastroenterology 1998;45:1787–94.
- [80] Radomski JS, Chojnacki KA, Mortiz MJ, et al. Results of liver transplantation for nodular regenerative hyperplasia. Am Surg 2000;66:1067–70.
- [81] Dumortier J, Boillot O, Chevallier M, et al. Familial occurrence of nodular regenerative hyperplasia of the liver: a report on three families. Gut 1999;45:289–94.
- [82] Krishna M, Keaveny AP, Genco PV, et al. Clinicopathological review of 18 cases of liver allografts lost due to bile duct syndrome. Transpl Proc 2005;37:2221–3.
- [83] Jawaid Q, Saeed ZA, Di Bisceglie AM, et al. Biliary-venous fistula complicating transjugular intrahepatic portosystemic shunt presenting with recurrent bacteremia, jaundice, anemia and fever. Am J Transpl 2003;3:1604–7.
- [84] Elariny HA, Mizrahi SS, Hayes DH, et al. Nodular regenerative hyperplasia: a controversial indication for orthotopic liver transplantation. Transpl Int 1994:7:309–13.
- [85] McDonald JA, Painter DM, Gallagher ND, et al. Nodular regenerative hyperplasia mimicking cirrhosis of the liver. Gut 1990;31:725-7.

- [86] Bonaccorsi-Riani E, Lerut JP. Liver transplantation and vascular tumors. Transpl Int 2010;23:686-91.
- [87] Ravaioli M, Grazi G, Dazzi A, et al. Survival benefit after liver transplantation: a single European center experience. Transplantation 2009;88:
- [88] Merion RM, Schaubel DE, Dykstra DM, et al. The survival benefit of liver trans-
- plantation. Am J Transpl 2005;53:307–13. [89] Perkins JD, Halldorson JB, Bakthavatsalam R, et al. Should liver transplantation in patients with model for end-stage liver disease scores < or = 14 be avoided? A decision analysis approach. Liver Transpl 2009;15:242–54.