

# **Idiopathic Noncirrhotic Portal Hypertension: An Appraisal**

#### Hwajeong Lee · Aseeb Ur Rehman M. Isabel Fiel<sup>1</sup>

Department of Pathology and Laboratory Medicine, Albany Medical Center, Albany, NY; <sup>1</sup>Department of Pathology, The Mount Sinai Medical Center, New York, NY, USA

Received: August 31, 2015 Accepted: September 23, 2015

#### **Corresponding Author**

Hwajeong Lee, MD Department of Pathology and Laboratory Medicine, Albany Medical Center, 47 New Scotland Ave., MC 81, Albany, NY 12208, USA Tel: +1-518-262-6254 Fax: +1-518-262-3663 E-mail: LeeH5@mail.amc.edu Idiopathic noncirrhotic portal hypertension is a poorly defined clinical condition of unknown etiology. Patients present with signs and symptoms of portal hypertension without evidence of cirrhosis. The disease course appears to be indolent and benign with an overall better outcome than cirrhosis, as long as the complications of portal hypertension are properly managed. This condition has been recognized in different parts of the world in diverse ethnic groups with variable risk factors, resulting in numerous terminologies and lack of standardized diagnostic criteria. Therefore, although the diagnosis of idiopathic noncirrhotic portal hypertension requires clinical exclusion of other conditions that can cause portal hypertension and histopathologic confirmation, this entity is under-recognized clinically as well as pathologically. Recent studies have demonstrated that variable histopathologic entities with different terms likely represent a histologic spectrum of a single entity of which obliterative portal venopathy might be an underlying pathogenesis. This perception calls for standardization of the nomenclature and formulation of widely accepted diagnostic criteria, which will facilitate easier recognition of this disorder and will highlight awareness of this entity.

Key Words: Idiopathic; Noncirrhotic; Hypertension, portal; Liver; Histopathology

Portal hypertension is a manifestation of increased resistance to portal venous flow due to prehepatic, intrahepatic, or posthepatic causes. The intrahepatic causes are further divided into presinusoidal, sinusoidal, and postsinusoidal causes. The two most common causes of portal hypertension are cirrhosis and schistosomiasis,<sup>1,2</sup> both of which are intrahepatic. When no definitive cause for portal hypertension is identified in the absence of cirrhosis, the condition is referred as an idiopathic noncirrhotic portal hypertension (INCPH).<sup>3</sup>

Although INCPH has been recognized for more than one century, the knowledge about this disorder is relatively limited due to clinical and pathologic under-recognition and lack of standardized nomenclature and diagnostic criteria. Recent morphologic studies have greatly enhanced our understanding about IN-CPH by demonstrating its wide histologic spectrum and its common associations with other systemic conditions. Moreover, these studies have revealed that diverse morphologic entities of different names, such as hepatoportal sclerosis (HPS), partial nodular transformation (PNT), incomplete septal cirrhosis (ISC), and nodular regenerative hyperplasia (NRH), indeed represent temporal and spatial heterogeneity of a single condition whose underlying pathogenesis is obliterative portal venopathy (OPV).<sup>4-7</sup>

Recently, Schouten et al.8 proposed INCPH as a unifying di-

agnostic terminology in order to encompass the variable histopathologic entities manifesting as portal hypertension in the absence of cirrhosis, with a clinical connotation in the terminology. Standardization of the nomenclature will not only promote optimal patient care, but will also facilitate sharing of knowledge and collaborative research, which will lead to development of guidelines for treatment and diagnostic criteria. This paper summarizes the historical background of INCPH including the evolution of the terminology and provides an updated review of its clinical and pathological aspects.

#### **DEFINITION AND DIAGNOSIS**

The Asian Pacific Association for the Study of the Liver (APASL) defines INCPH (referred as noncirrhotic portal fibrosis [NCPF]/ idiopathic portal hypertension [IPH]) as "a disease of uncertain etiology characterized by a periportal fibrosis and involvement of small and medium branches of the portal vein, resulting in the development of portal hypertension."<sup>9</sup> In Western countries, the condition is poorly characterized and does not have a widely accepted definition, possibly due to its rarity. Generally, it is regarded as a clinical entity of intrahepatic portal hypertension with no evidence of cirrhosis, other liver diseases that might be ac-

countable for portal hypertension, and splanchnic venous thrombosis. <sup>3,6,10,11</sup>

The diagnosis of INCPH is rendered in patients with portal hypertension after excluding portal vein thrombosis, Budd-Chiari syndrome, exposure to medications or toxins, splenic vein thrombosis, and other liver disease that can manifest as portal hypertension, followed by a confirmatory liver biopsy.<sup>3</sup> Since IN-CPH is a diagnosis of exclusion, this poses challenges to clinicians and pathologists, and many patients carry a presumed diagnosis of cirrhosis.<sup>3,12</sup>

## HISTORY AND NOMENCLATURE

Between 1884 and 1910, Banti<sup>13</sup> described patients with splenomegaly and anemia without hematologic disorders. He speculated that the natural history of this disorder consisted of three phases—initial phase of splenomegaly and anemia, followed by a transitional phase, and finally progressing to a terminal phase of gastrointestinal hemorrhage, liver failure, and death.<sup>14</sup> In retrospect, his cohort was heterogeneous and included patients with cirrhosis, tropical splenomegaly due to malaria, and INCPH.<sup>8</sup> This "Banti's syndrome" was thought to represent a primary splenic disorder with secondary changes in the liver, with endophlebitis as a common pathogenesis.<sup>15</sup>

The paradigm shift occurred in 1934, when McMichael<sup>16</sup> attributed the pathologic changes of the portal veins to portal hypertension, in patients with "hepatolienal fibrosis," i.e., splenomegaly without liver cirrhosis. In 1936, the Spleen Clinic at Columbia Presbyterian Hospital in New York reported 15 patients with splenomegaly with no evidence of cirrhosis or obstruction of the portal venous system.<sup>17</sup> Subsequently, in 1945, Whipple<sup>18</sup> reported that 26 of 93 patients with splenomegaly were without cirrhosis, schistosomiasis, or extrahepatic portal vein obstruction. The term "hepatoportal sclerosis (HPS)" was coined in 1965 by Mikkelsen et al.<sup>19</sup> for this condition. In their paper, the authors documented histologic evidence of phlebosclerosis of the intrahepatic and extrahepatic branches of the portal vein in 36 patients with noncirrhotic portal hypertension.<sup>19</sup> Phlebosclerosis was recognized as partial or complete obliteration of the portal vein lumen. Comparable histologic observation was reported in a study from Calcutta, India, wherein the authors used the term "idiopathic portal hypertension (IPH)" in the title and "noncirrhotic portal fibrosis (NCPF)" in the text in order to designate portal hypertension without cirrhosis or extrahepatic portal obstruction.<sup>20</sup> In addition, this study demonstrated a better prognosis of NCPF/IPH compared to that of cirrhosis. The term

NCPF was subsequently endorsed by the Indian Council of Medical Research.

The pathogenic terminology "obliterative portal venopathy (OPV)" was introduced by Nayak and Ramalingaswami<sup>21</sup> in their pathologic study of noncirrhotic portal hypertension. OPV was characterized by segmental, conspicuous subendothelial thickening of large- and medium-sized intrahepatic portal vein branches. In addition, scarring and obliteration of small portal vein branches along with an increased number of small vascular channels within the portal tracts and incomplete thin fibrous septa were noted.<sup>21</sup> In Japan, the term IPH was used in a national survey performed by the Ministry of Health and Welfare.<sup>22</sup> Other names given to this disorder include noncirrhotic intrahepatic portal hypertension, benign intrahepatic portal hypertension, and idiopathic presinusoidal portal hypertension.<sup>6,14,23,24</sup> To date, the names OPV and HPS have been commonly used in the Western literature, and IPH and NCPF have been widely used in the Eastern regions. The unifying term INCPH was proposed in a review paper by Shouten *et al*,<sup>8</sup> since this nomenclature addresses both clinical and histopathological aspects of the entity.

# ASSOCIATED HISTOPATHOLOGIC ENTITIES OF IDIOPATHIC NONCIRRHOTIC PORTAL HYPERTENSION

NRH of the liver was first described by Ranstrom in 1953,<sup>25</sup> in a patient with Felty's syndrome, and was called "miliary hepatocellular adenomatosis." The term NRH was used by Steiner in 1959<sup>26</sup> as a descriptive histopathologic term to be distinguished from cirrhosis. Subsequently, case reports and case series have revealed that a subset of patients with NRH present with portal hypertension.<sup>7</sup> This association was confirmed in a largescale autopsy study, wherein 2.6% of cases had NRH, and 4.7% of these were found to have evidence of portal hypertension. Moreover, all NRH cases showed obliterative changes of the portal veins.<sup>27</sup>

ISC was described by Popper in 1966<sup>28</sup> as a subtype of macronodular cirrhosis, wherein inconspicuous, large regenerative nodules are vaguely delineated by thin and frequently incomplete septa. Some authors postulated that ISC represents regressed cirrhosis.<sup>29</sup>

PNT of the liver was described by Sherlock *et al.* in 1966,<sup>30</sup> in four cases of portal hypertension, three of which were from autopsy. In PNT, the liver parenchyma adjacent to the hilum shows macroscopic and microscopic nodular transformation without advanced fibrosis, while the periphery is either atrophic or

normal. The authors coined the term PNT to avoid confusion with other nodular lesions of the liver, such as cirrhosis (diffuse nodular transformation with extensive fibrosis), focal nodular hyperplasia (focal nodularity usually in the periphery, without portal hypertension), and NRH (diffuse nodular transformation without significant fibrosis). Histologic features of OPV were not evaluated in this original study; however, subsequent morphometric study suggested that portal vein obliteration might be involved in the pathogenesis of PNT.<sup>31</sup>

Although these entities were initially reported as distinct disorders, subsequent morphologic studies demonstrated that NRH, ISC, and PNT had overlapping clinical and pathologic features with INCPH, supporting that these histopathologic entities share a common etiopathogenesis and most likely represent part of the histologic spectrum of a single condition.<sup>4-7</sup>

## **EPIDEMIOLOGY**

INCPH is commonly reported in developing countries and in lower socioeconomic groups.<sup>32,33</sup> INCPH is a common cause of portal hypertension in Japan and the Indian Subcontinent, constituting up to 30% and 40% of the cases, respectively, while only 3%–5% of portal hypertension in Western countries is attributed to INCPH.<sup>32,34,35</sup> However, the true prevalence of IN-CPH might be higher since patients are frequently misdiagnosed as having cirrhosis. Additionally, a significant proportion of such patients is in the subclinical phase of INCPH and might go unrecognized.<sup>3,12,27</sup>

A male predilection has been reported in India and the West, whereas INCPH is more common in women in Japan.<sup>36,40</sup> The age of onset of INCPH tends to be younger in patients from India (25–35 years) compared to Japan (43–56 years).<sup>36,40</sup> Limited data from the West have shown that the median age of onset is about 40 years.<sup>8</sup> INCPH has also been reported in children.<sup>41,45</sup>

### **ETIOLOGY**

No definite etiology is identified in more than half of the patients with INCPH.<sup>46</sup> Nevertheless, INCPH has been frequently reported in a multitude of immunologic disorders, including systemic lupus erythematosus, myasthenia gravis, systemic sclerosis, celiac disease, thyroiditis, rheumatoid arthritis, Crohn's disease, Felty's syndrome, Sjogren's syndrome, autoimmune hepatitis, primary biliary cirrhosis, common variable immunodeficiency, and hypergammaglobulinemia, raising the possibility of an immunologic cause as an underlying etiology.<sup>8,25,46-55</sup> A survey from Japan showed that about 70% of female patients with INCPH had anti-DNA antibodies, and 24% and 21.5% showed antinuclear antibodies and antimicrosomal antibodies, respectively.<sup>2,56</sup> Likewise, an increased incidence of immune complex-associated glomerulonephritis was reported in INCPH patients following spleno-renal shunt, compared to those with normal liver.<sup>57</sup>

Higher prevalence of INCPH in lower socioeconomic groups and experimental animal studies indicate an infectious etiology.<sup>3,52,58,59</sup> Especially in the West, INCPH is increasingly recognized in human immunodeficiency virus (HIV) patients.<sup>3,32</sup> Earlier studies have postulated that the use of didanosine, an antiviral medication of the reverse transcriptase inhibitor class with a potential for mitochondrial toxicity, might be associated with development of INCPH.<sup>60,61</sup> However, a recent multicenter casecontrol study showed that some of these patients were genetically predisposed to develop this condition.<sup>62</sup> In that study, a subset of HIV patients with prior exposure to didanosine and who subsequently developed INCPH was found to be associated with higher frequency of four specific single-nucleotide polymorphisms (SNPs) at the two genes coding enzymes of purine metabolism.<sup>62</sup> Moreover, the cumulative risk of developing INCPH was postulated to be 100% in the presence of all four SNPs. Alternatively, direct virus-induced sinusoidal endothelial cell injury might lead to INCPH in HIV patients.<sup>63</sup> Therefore, it is difficult to identify the precise cause of INCPH in HIV patients.

In addition to didanosine in HIV patients, exposure to various medications, chemicals, and toxins has been reported to be associated with INCPH.<sup>3,8,32,36</sup> For example, history of pica was noted in 46% of INCPH patients in Iran,<sup>64</sup> and radiation and chemotherapy have been reported to result in INCPH.<sup>65,66</sup>

Occurrence of INCPH in patients with congenital disorders including Adams-Oliver syndrome, Turner syndrome, phosphomannose isomerase deficiency, and familial cases of INCPH indicate a certain genetic makeup in these patients,<sup>3,45,67-72</sup> making them susceptible to INCPH. In a report of four families with INCPH, six of seven members (85.5%) with INCPH were shown to be HLA-DR3 positive.<sup>72</sup>

Lastly, the association between hypercoagulability and INCPH is relatively well established. Up to 54% of INCPH patients have been reported to be thrombophilic,<sup>6,32,73</sup> with secondary portal vein thrombosis being relatively common. In addition, some of the characteristic histologic features of INCPH, such as obliteration and muscular hypertrophy of portal venous branches, might be explained by a prior/persistent thromboembolic event.<sup>3</sup> Thrombotic changes have also been noted within the portal veins and their larger branches in autopsies of INCPH patients.<sup>4</sup> In

HIV patients, acquired protein S deficiency with resultant thrombophilia and INCPH has been reported,<sup>74</sup> suggesting a role of hypercoagulability in these patients. Likewise, liver biopsies from patients with primary portal vein thrombosis without cirrhosis frequently show phlebosclerosis and NRH.<sup>66,75</sup> Given the association between INCPH and hypercoagulability, anticoagulation has been advocated as a potential treatment option for INCPH.<sup>6</sup>

#### **CLINICAL PRESENTATION**

Patients with INCPH usually present with signs and symptoms associated with complications of portal hypertension, including upper gastrointestinal variceal bleeding, splenomegaly, and hypersplenism (anemia, thrombocytopenia, and leukopenia). The hepatic venous pressure gradient, the difference between wedged and free hepatic venous pressures, is significantly lower in INCPH than in cirrhosis and might be normal or only mildly elevated. In contrast, portal venous pressure is markedly elevated. These findings are indicative of presinusoidal portal hypertension.<sup>32,58,76</sup> Anorectal varices are also common in INCPH, but bleeding from anorectal varices is uncommon.<sup>77</sup> Ascites, encephalopathy, hepatorenal syndrome, and jaundice can occur with a lower frequency, and some patients present with extrahepatic portal vein thrombosis.<sup>3,12,32,78</sup> Liver enzymes can be normal or slightly abnormal; presentation with isolated liver enzyme abnormalities was previously reported in 20% of INCPH cases.46 Hepatic synthetic function is mostly preserved but can be rarely compromised, requiring liver transplantation.<sup>79</sup>

## **IMAGING STUDIES**

Ultrasonography might show nodularity of the liver surface and thickened portal venous wall.<sup>4,78,80</sup> Computed tomography and magnetic resonance imaging can show signs of portal hypertension, extrahepatic portal vein thrombosis, intrahepatic portal abnormalities, nodular liver contour, and hypertrophy of the caudate lobe with atrophy of segment IV. The latter two features are more commonly seen in cirrhosis.<sup>70,81</sup> When measured using elastography, the mean liver stiffness in INCPH ( $8.4 \pm 3.3$  kPa by transient elastography and 1.56 [0.98-2.37] m/sec by acoustic radiation force impulse elastography) is lower than that of cirrhosis ( $40.9 \pm 20.5$  kPa and 2.44 [1.08-3.83] m/sec, respectively).<sup>76,82</sup>

### PATHOLOGIC FEATURES

The gross appearance of the liver is heterogeneous and can be

normal, enlarged, or atrophic with a smooth, wrinkled, or nodular surface (Fig. 1).<sup>9,21,32</sup> In patients requiring liver transplantation for advanced INCPH, the explanted liver tends to be atrophic with frequent surface nodularity.<sup>12,79</sup> Subcapsular septation, prominence of portal tracts near the surface, and sclerosis of portal vein branches with or without organized thrombi have been described.<sup>9,21,40,83</sup> Relative hypertrophy of the right lobe and atrophy of the left lobe are common findings.<sup>21</sup> The cut surface might be slightly nodular or partially nodular near the hepatic hilum.<sup>21,79</sup>

The histopathological features of INCPH vary and are dependent on the phase of the disease as well as the area sampled.<sup>40</sup> Variable combinations of these histological components such as OPV, variable portal fibrosis, vascular abnormalities, and NRH can be seen. The hallmark of INCPH is OPV, characterized by dense fibrosis/sclerosis of the portal vein along with portal/periportal fibrosis, phlebosclerosis of portal vein branches with resultant decrease of the lumen (Fig. 2), an increase in the number of portal vascular channels (Fig. 3), and arterialization of the portal vein branches. In addition, there can be portal shunting vessels that directly connect periportal areas with the hepatic

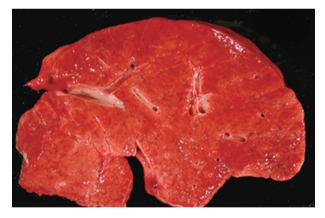

Fig. 1. Gross cut surface of a liver with idiopathic noncirrhotic portal hypertension demonstrates vague nodularity without cirrhosis.

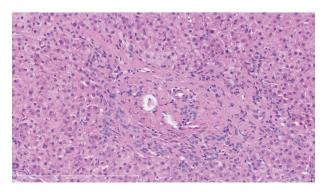

Fig. 2. Phlebosclerosis with narrowed venous lumen.

lobule (Fig. 4). Mild lymphocytic portal inflammation and mild bile ductular proliferation might be seen.<sup>11,12,21,66</sup> Changes in the lobules include diffuse or focal nodular regeneration (Fig. 5), dilated sinusoids (megasinusoids) (Fig. 6), increased number of venous profiles per lobule (Fig. 7), with architectural distortion (Fig. 8), and incomplete septa, i.e., slender fibrous septa originating from a portal tract that blindly ends in the lobule, perisinusoidal fibrosis, and perivenular fibrosis.3,6,8,11,12,32,66,79 Portal tract remnants, or rudimentary/hypoplastic portal tracts-small portal tracts wherein the lumen of the bile duct or artery is smaller than adjacent hepatocytes, with inconspicuous or sometimes absent portal vein branches-might be identified (Fig. 9). The above histologic features are consistently reported in IN-CPH; however, the specificity of individual histologic findings remains unclear. For example, portal fibrosis and portal venous obliteration have also been seen in control livers without IN-CPH.<sup>4</sup> Similarly, the histologic features of INCPH were seen in patients with multiple comorbidities, without established diagnosis of INCPH.<sup>11</sup>

Verheij et al.66 evaluated variable histologic features of INCPH

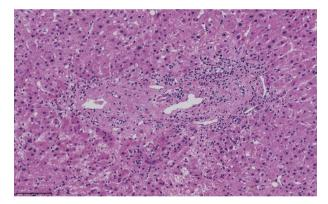

Fig. 3. Portal sclerosis associated with increased number of vascular channels.

in Western patients and found that portal tract remnants, phlebosclerosis of portal vein branches, and NRH are more common in INCPH compared to noncirrhotic portal vein thrombo-

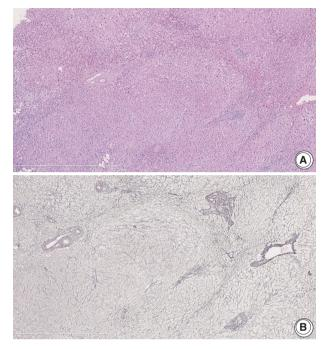

Fig. 5. (A) Regenerative nodules of the lobule without cirrhosis. (B) Reticulin stain of the corresponding area highlights regenerative nodules.

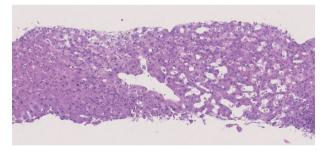

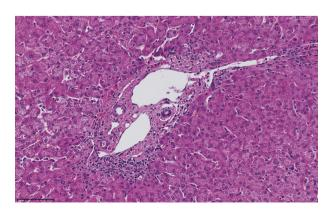

Fig. 4. Abnormally dilated portal venous branches associated with herniation of the vein into the hepatic lobule (shunt vessel).

Fig. 6. Dilated sinusoids (also known as megasinusoids).

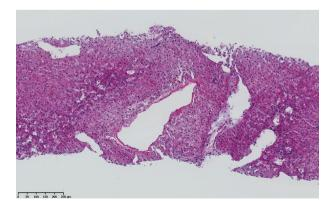

Fig. 7. Abnormally dilated veins in the lobule.

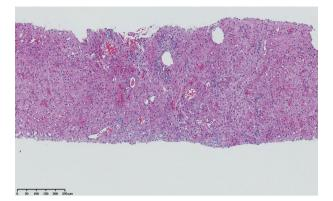

Fig. 8. Distorted hepatic architecture in idiopathic noncirrhotic portal hypertension.

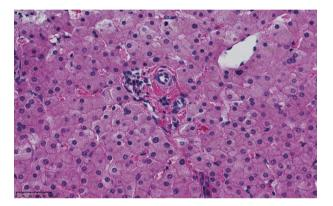

Fig. 9. Hypoplastic/rudimentary portal tract.

sis. In contrast, sinusoidal dilatation, shunting vessels, increased number of portal vessels, and increased number of veins per lobule were suggested to represent secondary changes of portal hypertension.<sup>66</sup> In addition, NRH was significantly more common in HIV-associated INCPH, whereas portal tract remnants were frequent in INCPH without HIV. Nevertheless, no correlation has been found between the histomorphology and clinical signs of portal hypertension.<sup>66</sup>

# TREATMENT AND OUTCOME

The treatment primarily consists of controlling and preventing the symptoms of portal hypertension, especially variceal bleeding. The management strategy used for cirrhotic patients with portal hypertension is currently being used for INCPH, with a favorable long-term outcome.<sup>10</sup> For example, acute hemorrhage from esophageal varices is treated with combined vasoactive drugs and endoscopic variceal ligation/sclerotherapy. Transjugular intrahepatic porto systemic shunting (TIPS) can be offered to patients who fail to respond to endoscopic therapy or those with recurrent bleeding. Prophylaxis for variceal bleeding consists of the use of non-selective beta blockers, endoscopic variceal ligation, or TIPS in selected patients.<sup>3,84</sup> In addition, any drugs associated with development of INCPH are discontinued, and medical conditions associated with INCPH should be treated.<sup>3</sup>

Preliminary data suggests that anticoagulation for thrombophilic INCPH patients might be beneficial. In a case series, eight of 15 INCPH patients with complete or partial portal vein thrombosis responded to anticoagulation with some degree of recanalization.<sup>10</sup> Also, early anticoagulation for INCPH patients with hypercoagulability appeared to show a favorable clinical outcome (no death or liver transplantation),<sup>46</sup> and anticoagulation therapy improved liver function tests in a patient with HIV and INCPH.<sup>85</sup>

A small number of INCPH patients have undergone liver transplantation for complicated portal hypertension. Most of these patients carried a presumed diagnosis of cirrhosis prior to transplant.<sup>12,79</sup> Two patients developed histologic features of INCPH in the allograft biopsies within 1 year of the transplantation, and one of them subsequently developed recurrent portal hypertension.<sup>12</sup>

Although variceal bleeding is common, the overall long-term prognosis of INCPH appears to be better than that of cirrhosis, possibly due to preserved hepatic function in a majority of the patients.<sup>3,10,20,46</sup>

#### CONCLUSION

INCPH is a rare condition that has been under-recognized both clinically and pathologically. Many different terms have been used to describe this entity, adding to the confusion. Although its management primarily focuses on the control and prophylaxis of complications of portal hypertension, the etiopathogenesis and natural history of INCPH appear distinct from those of cirrhosis. Recognition of the clinical presentation, histopathology, and associated risk factors of INCPH will enable the correct classification of patients with INCPH.

#### **Conflicts of Interest**

No potential conflict of interest relevant to this article was reported.

#### REFERENCES

 Berzigotti A, Seijo S, Reverter E, Bosch J. Assessing portal hypertension in liver diseases. Expert Rev Gastroenterol Hepatol 2013; 7: 141-55.

- Rajekar H, Vasishta RK, Chawla YK, Dhiman RK. Noncirrhotic portal hypertension. J Clin Exp Hepatol 2011; 1: 94-108.
- 3. Schouten JN, Verheij J, Seijo S. Idiopathic non-cirrhotic portal hypertension: a review. Orphanet J Rare Dis 2015; 10: 67.
- Nakanuma Y, Hoso M, Sasaki M, *et al.* Histopathology of the liver in non-cirrhotic portal hypertension of unknown aetiology. Histopathology 1996; 28: 195-204.
- Sciot R, Staessen D, Van Damme B, et al. Incomplete septal cirrhosis: histopathological aspects. Histopathology 1988; 13: 593-603.
- Hillaire S, Bonte E, Denninger MH, et al. Idiopathic non-cirrhotic intrahepatic portal hypertension in the West: a re-evaluation in 28 patients. Gut 2002; 51: 275-80.
- Wanless IR, Godwin TA, Allen F, Feder A. Nodular regenerative hyperplasia of the liver in hematologic disorders: a possible response to obliterative portal venopathy. A morphometric study of nine cases with an hypothesis on the pathogenesis. Medicine (Baltimore) 1980; 59: 367-79.
- Schouten JN, Garcia-Pagan JC, Valla DC, Janssen HL. Idiopathic noncirrhotic portal hypertension. Hepatology 2011; 54: 1071-81.
- Sarin SK, Kumar A, Chawla YK, *et al.* Noncirrhotic portal fibrosis/ idiopathic portal hypertension: APASL recommendations for diagnosis and treatment. Hepatol Int 2007; 1: 398-413.
- Siramolpiwat S, Seijo S, Miquel R, *et al.* Idiopathic portal hypertension: natural history and long-term outcome. Hepatology 2014; 59: 2276-85.
- Lee H, Ainechi S, Singh M, Ells PF, Sheehan CE, Lin J. Histological spectrum of idiopathic noncirrhotic portal hypertension in liver biopsies from dialysis patients. Int J Surg Pathol 2015; 23: 439-46.
- Krasinskas AM, Eghtesad B, Kamath PS, Demetris AJ, Abraham SC. Liver transplantation for severe intrahepatic noncirrhotic portal hypertension. Liver Transpl 2005; 11: 627-34.
- Banti G. Splenomegalie mit Leberzirrhose. Beitr Pathol Anat 1889; 24: 21-33.
- Okudaira M, Ohbu M, Okuda K. Idiopathic portal hypertension and its pathology. Semin Liver Dis 2002; 22: 59-72.
- Lubitz JM, Scott DW Jr. Banti's syndrome with multiple aneurysms and thromboses of the splenic blood vessels. Ann Intern Med 1947; 26: 594-9.
- McMichael J. The pathology of hepatolienal fibrosis. J Pathol Bacteriol 1934; 39: 481-502.
- Rousselot LM. The role of congestion (portal hypertension) in socalled Banti's syndrome: a clinical and pathologic study of thirtyone cases with the late results following splenectomy. JAMA 1936; 107: 1788-93.
- 18. Whipple AO. The problem of portal hypertension in relation to the

hepatosplenopathies. Ann Surg 1945; 122: 449-75.

- Mikkelsen WP, Edmondson HA, Peters RL, Redeker AG, Reynolds TB. Extra- and intrahepatic portal hypertension without cirrhosis (hepatoportal sclerosis). Ann Surg 1965; 162: 602-20.
- Boyer JL, Sen Gupta KP, Biswas SK, et al. Idiopathic portal hypertension: comparison with the portal hypertension of cirrhosis and extrahepatic portal vein obstruction. Ann Intern Med 1967; 66: 41-68.
- Nayak NC, Ramalingaswami V. Obliterative portal venopathy of the liver: associated with so-called idiopathic portal hypertension or tropical splenomegaly. Arch Pathol 1969; 87: 359-69.
- 22. Kobayashi Y, Inokuchi K, Saku M. Epidemiology of idiopathic portal hypertension based on a nation-wide survey. In: Suguira M, ed. Report of the Ministry of Health and Welfare Research Committee on Idiopathic Portal Hypertension. Tokyo: Japan Ministry of Health and Welfare, 1976; 10-5.
- Levison DA, Kingham JG, Dawson AM, Stansfeld AG. Slow cirrhosis: or no cirrhosis? A lesion causing benign intrahepatic portal hypertension. J Pathol 1982; 137: 253-72.
- Polish E, Christie J, Cohen A, Sullivan B Jr. Idiopathic presinusoidal portal hypertension (Banti's syndrome). Ann Intern Med 1962; 56: 624-7.
- Ranstrom S. Miliary hepatocellular adenomatosis. Acta Pathol Microbiol Scand 1953; 33: 225-9.
- Steiner PE. Nodular regenerative hyperplasia of the liver. Am J Pathol 1959; 35: 943-53.
- Wanless IR. Micronodular transformation (nodular regenerative hyperplasia) of the liver: a report of 64 cases among 2,500 autopsies and a new classification of benign hepatocellular nodules. Hepatology 1990; 11: 787-97.
- Popper H. What are the major types of hepatic cirrhosis? In: Ingelfinger F, Relman A, Finland M, eds. Controversy in internal medicine. Philadelphia: W.B. Saunders, 1966; 233-43.
- Wanless IR, Nakashima E, Sherman M. Regression of human cirrhosis: morphologic features and the genesis of incomplete septal cirrhosis. Arch Pathol Lab Med 2000; 124: 1599-607.
- Sherlock S, Feldman CA, Moran B, Scheuer PJ. Partial nodular transformation of the liver with portal hypertension. Am J Med 1966; 40: 195-203.
- Wanless IR, Lentz JS, Roberts EA. Partial nodular transformation of liver in an adult with persistent ductus venosus: review with hypothesis on pathogenesis. Arch Pathol Lab Med 1985; 109: 427-32.
- Aggarwal S, Fiel MI, Schiano TD. Obliterative portal venopathy: a clinical and histopathological review. Dig Dis Sci 2013; 58: 2767-76.
- Hallenbeck GA, Adson MA. Esophagogastric varices without hepatic cirrhosis: a clinical study of treatment for their bleeding in 72 cases. Arch Surg 1961; 83: 370-83.

- 34. Okuda K, Nakashima T, Okudaira M, et al. Liver pathology of idiopathic portal hypertension: comparison with non-cirrhotic portal fibrosis of India. The Japan idiopathic portal hypertension study. Liver 1982; 2: 176-92.
- Iber FL. Obliterative portal venopathy of the liver and "idiopathic portal hypertension". Ann Intern Med 1969; 71: 660-1.
- Sarin SK. Non-cirrhotic portal fibrosis. J Gastroenterol Hepatol 2002; 17 Suppl 3: S214-23.
- Villeneuve JP, Huet PM, Joly JG, et al. Idiopathic portal hypertension. Am J Med 1976; 61: 459-64.
- Kingham JG, Levison DA, Stansfeld AG, Dawson AM. Non-cirrhotic intrahepatic portal hypertension: a long term follow-up study. Q J Med 1981; 50: 259-68.
- Eapen CE, Nightingale P, Hubscher SG, et al. Non-cirrhotic intrahepatic portal hypertension: associated gut diseases and prognostic factors. Dig Dis Sci 2011; 56: 227-35.
- Okuda K. Non-cirrhotic portal hypertension versus idiopathic portal hypertension. J Gastroenterol Hepatol 2002; 17 Suppl 3: S204-13.
- Moran CA, Mullick FG, Ishak KG. Nodular regenerative hyperplasia of the liver in children. Am J Surg Pathol 1991; 15: 449-54.
- 42. Kochin I, Magid M, Arnon R, Glasscock A, Kerkar N, Miloh T. Variceal bleeding in an adolescent with HIV diagnosed with hepatoportal sclerosis and nodular regenerative hyperplasia. J Pediatr Gastroenterol Nutr 2010; 50: 340-3.
- 43. Tinsa F, Brini I, El May A, Bousnina D, Boussetta K, Bousnina S. Nodular regenerative hyperplasia of the liver, celiac disease and Sjogren's syndrome in a child. Gastroenterol Clin Biol 2010; 34: 40-2.
- 44. Yilmaz G, Sari S, Egritas O, Dalgic B, Akyol G. Hepatoportal sclerosis in childhood: some presenting with cholestatic features (a reevaluation of 12 children). Pediatr Dev Pathol 2012; 15: 107-13.
- Franchi-Abella S, Fabre M, Mselati E, et al. Obliterative portal venopathy: a study of 48 children. J Pediatr 2014; 165: 190-3.e2.
- Cazals-Hatem D, Hillaire S, Rudler M, et al. Obliterative portal venopathy: portal hypertension is not always present at diagnosis. J Hepatol 2011; 54: 455-61.
- Tsuneyama K, Harada K, Katayanagi K, et al. Overlap of idiopathic portal hypertension and scleroderma: report of two autopsy cases and a review of literature. J Gastroenterol Hepatol 2002; 17: 217-23.
- Austin A, Campbell E, Lane P, Elias E. Nodular regenerative hyperplasia of the liver and coeliac disease: potential role of IgA anticardiolipin antibody. Gut 2004; 53: 1032-4.
- 49. Agrawal M, Rahmani R, Nakkala K, Fiel MI, Schiano T. Hepatoportal sclerosis (obliterative portal venopathy) and nodular regenerative hyperplasia in a patient with myasthenia gravis: a case report and review of the published work. Hepatol Res 2013; 43: 999-1003.

- Mori K, Ishimura E, Goto H, *et al.* Idiopathic portal hypertension associated with high serum titer of autoantibodies and liver dysfunction. J Gastroenterol 1996; 31: 123-8.
- Saito K, Nakanuma Y, Takegoshi K, et al. Non-specific immunological abnormalities and association of autoimmune diseases in idiopathic portal hypertension: a study by questionnaire. Hepatogastroenterology 1993; 40: 163-6.
- Kogawa H, Migita K, Ito M, *et al.* Idiopathic portal hypertension associated with systemic sclerosis and Sjogren's syndrome. Clin Rheumatol 2005; 24: 544-7.
- Leung VK, Loke TK, Luk IS, *et al.* Nodular regenerative hyperplasia of the liver associated with systemic lupus erythematosus: three cases. Hong Kong Med J 2009; 15: 139-42.
- Park YW, Woo H, Jeong YY, Lee JH, Park JJ, Lee SS. Association of nodular regenerative hyperplasia of the liver with porto-pulmonary hypertension in a patient with systemic lupus erythematosus. Lupus 2006; 15: 686-8.
- 55. Malamut G, Ziol M, Suarez F, et al. Nodular regenerative hyperplasia: the main liver disease in patients with primary hypogammaglobulinemia and hepatic abnormalities. J Hepatol 2008; 48: 74-82.
- 56. Nakanuma Y, Nonomura A, Hayashi M, et al. Pathology of the liver in "idiopathic portal hypertension" associated with autoimmune disease. The Ministry of Health and Welfare Disorders of Portal Circulation Research Committee. Acta Pathol Jpn 1989; 39: 586-92.
- Dash SC, Bhuyan UN, Dinda AK, et al. Increased incidence of glomerulonephritis following spleno-renal shunt surgery in non-cirrhotic portal fibrosis. Kidney Int 1997; 52: 482-5.
- Sarin SK, Kapoor D. Non-cirrhotic portal fibrosis: current concepts and management. J Gastroenterol Hepatol 2002; 17: 526-34.
- Sarin SK, Khanna R. Non-cirrhotic portal hypertension. Clin Liver Dis 2014; 18: 451-76.
- 60. Kovari H, Ledergerber B, Peter U, et al. Association of noncirrhotic portal hypertension in HIV-infected persons and antiretroviral therapy with didanosine: a nested case-control study. Clin Infect Dis 2009; 49: 626-35.
- Schiano TD, Uriel A, Dieterich DT, Fiel MI. The development of hepatoportal sclerosis and portal hypertension due to didanosine use in HIV. Virchows Arch 2011; 458: 231-5.
- Vispo E, Cevik M, Rockstroh JK, *et al*. Genetic determinants of idiopathic noncirrhotic portal hypertension in HIV-infected patients. Clin Infect Dis 2013; 56: 1117-22.
- 63. Scoazec JY, Marche C, Girard PM, et al. Peliosis hepatis and sinusoidal dilation during infection by the human immunodeficiency virus (HIV): an ultrastructural study. Am J Pathol 1988; 131: 38-47.
- Vakili C, Farahvash MJ, Bynum TE. "Endemic" idiopathic portal hypertension: report on 32 patients with non-cirrhotic portal fibrosis.

World J Surg 1992; 16: 118-24.

- Barnard JA, Marshall GS, Neblett WW, Gray G, Ghishan FK. Noncirrhotic portal fibrosis after Wilms' tumor therapy. Gastroenterology 1986; 90: 1054-6.
- Verheij J, Schouten JN, Komuta M, et al. Histological features in western patients with idiopathic non-cirrhotic portal hypertension. Histopathology 2013; 62: 1083-91.
- 67. Girard M, Amiel J, Fabre M, Pariente D, Lyonnet S, Jacquemin E. Adams-Oliver syndrome and hepatoportal sclerosis: occasional association or common mechanism? Am J Med Genet A 2005; 135: 186-9.
- Roulot D. Liver involvement in Turner syndrome. Liver Int 2013; 33: 24-30.
- de Lonlay P, Seta N. The clinical spectrum of phosphomannose isomerase deficiency, with an evaluation of mannose treatment for CDG-Ib. Biochim Biophys Acta 2009; 1792: 841-3.
- Albuquerque A, Cardoso H, Lopes J, Cipriano A, Carneiro F, Macedo G. Familial occurrence of nodular regenerative hyperplasia of the liver. Am J Gastroenterol 2013; 108: 150-1.
- Dumortier J, Boillot O, Chevallier M, *et al.* Familial occurrence of nodular regenerative hyperplasia of the liver: a report on three families. Gut 1999; 45: 289-94.
- 72. Sarin SK, Mehra NK, Agarwal A, Malhotra V, Anand BS, Taneja V. Familial aggregation in noncirrhotic portal fibrosis: a report of four families. Am J Gastroenterol 1987; 82: 1130-3.
- Köksal AS, Köklü S, Ibiş M, et al. Clinical features, serum interleukin-6, and interferon-gamma levels of 34 turkish patients with hepatoportal sclerosis. Dig Dis Sci 2007; 52: 3493-8.
- Mallet VO, Varthaman A, Lasne D, *et al*. Acquired protein S deficiency leads to obliterative portal venopathy and to compensatory nodular regenerative hyperplasia in HIV-infected patients. AIDS 2009; 23: 1511-8.
- Tublin ME, Towbin AJ, Federle MP, Nalesnik MA. Altered liver morphology after portal vein thrombosis: not always cirrhosis. Dig Dis Sci 2008; 53: 2784-8.

- Seijo S, Reverter E, Miquel R, *et al.* Role of hepatic vein catheterisation and transient elastography in the diagnosis of idiopathic portal hypertension. Dig Liver Dis 2012; 44: 855-60.
- Chawla Y, Dilawari JB. Anorectal varices: their frequency in cirrhotic and non-cirrhotic portal hypertension. Gut 1991; 32: 309-11.
- Dhiman RK, Chawla Y, Vasishta RK, *et al.* Non-cirrhotic portal fibrosis (idiopathic portal hypertension): experience with 151 patients and a review of the literature. J Gastroenterol Hepatol 2002; 17: 6-16.
- 79. Isabel Fiel M, Thung SN, Hytiroglou P, Emre S, Schiano TD. Liver failure and need for liver transplantation in patients with advanced hepatoportal sclerosis. Am J Surg Pathol 2007; 31: 607-14.
- Ludwig J, Hashimoto E, Obata H, Baldus WP. Idiopathic portal hypertension: a histopathological study of 26 Japanese cases. Histopathology 1993; 22: 227-34.
- Krishnan P, Fiel MI, Rosenkrantz AB, et al. Hepatoportal sclerosis: CT and MRI appearance with histopathologic correlation. AJR Am J Roentgenol 2012; 198: 370-6.
- Furuichi Y, Moriyasu F, Taira J, et al. Noninvasive diagnostic method for idiopathic portal hypertension based on measurements of liver and spleen stiffness by ARFI elastography. J Gastroenterol 2013; 48: 1061-8.
- Kage M, Arakawa M, Fukuda K, Kojiro M. Pathomorphologic study on the extrahepatic portal vein in idiopathic portal hypertension. Liver 1990; 10: 209-16.
- 84. Garcia-Tsao G, Sanyal AJ, Grace ND, Carey WD; Practice Guidelines Committee of American Association for Study of Liver Diseases; Practice Parameters Committee of American College of Gastroenterology. Prevention and management of gastroesophageal varices and variceal hemorrhage in cirrhosis. Am J Gastroenterol 2007; 102: 2086-102.
- Bihl F, Janssens F, Boehlen F, Rubbia-Brandt L, Hadengue A, Spahr L. Anticoagulant therapy for nodular regenerative hyperplasia in a HIV-infected patient. BMC Gastroenterol 2010; 10: 6.